INTERTUBULAR DENTIN



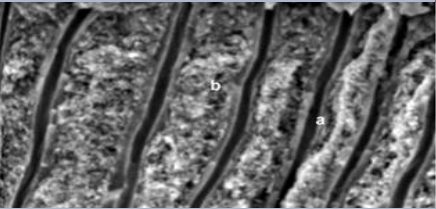

PERITUBULAR DENTIN

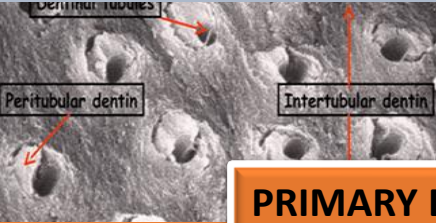

PRIMARY DENTIN

MANTLE DENTIN



CIRCUMPULPAL DENTIN



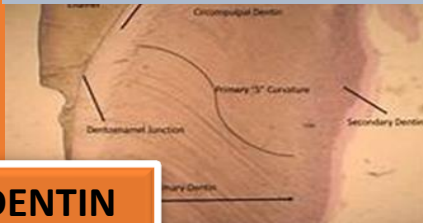

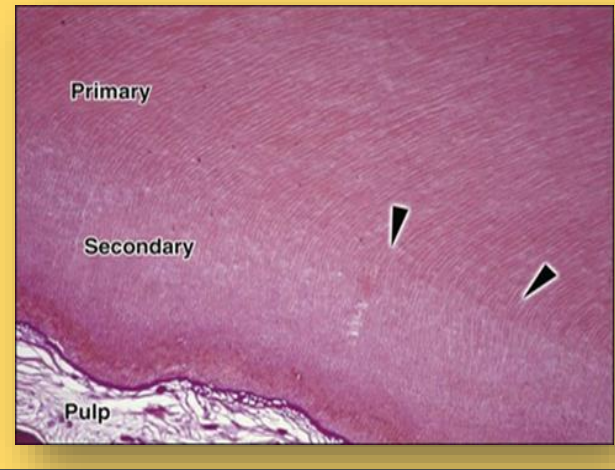

SECONDARY DENTIN



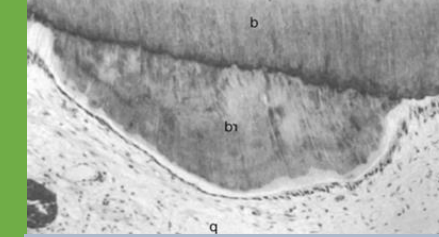

REPARATIVE DENTIN



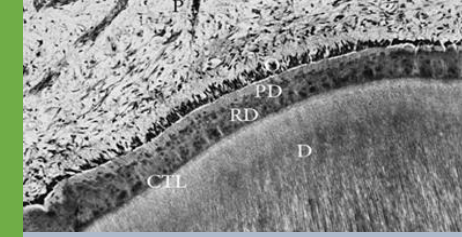

REACTIONARY DENTIN



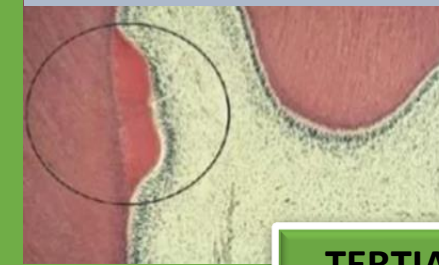

TERTIARY DENTIN



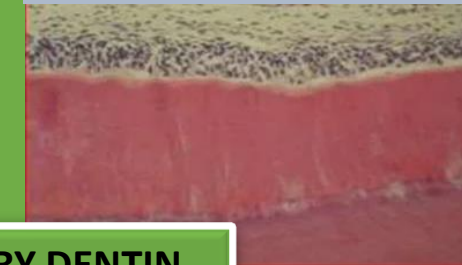

DENTIN: "AN EYEOPENER"

GLOBULAR DENTIN

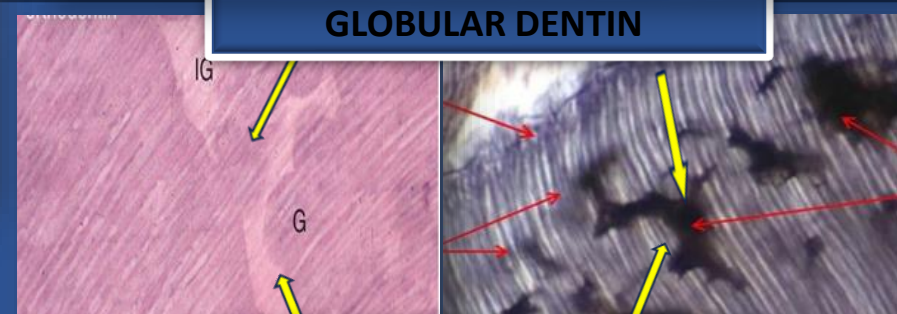

INTERGLOBULAR DENTIN

SCLEROTIC DENTIN



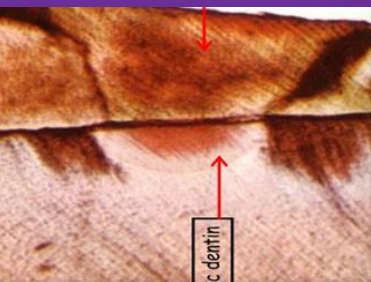

DEAD TRACTS



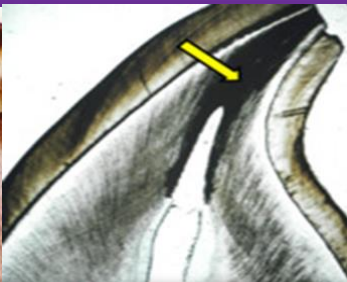

CHANGES SEEN IN DENTIN

