

RECENT TRENDS IN EXCAVATION OF DENTAL CARIES

Chemico- mechanical excavation



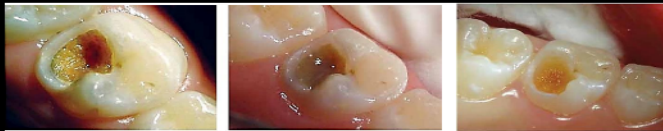

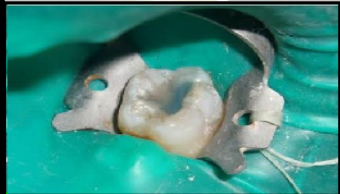

Papacarie

Cariesolv

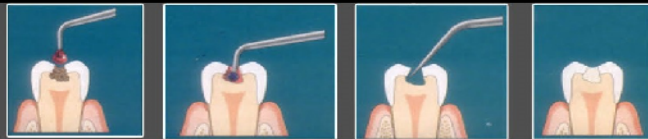

softening of the carious lesion with Cariesolv Gel Gentle excavation of the carious lesion Complete removal of caries Restored tooth

Mechanical excavation



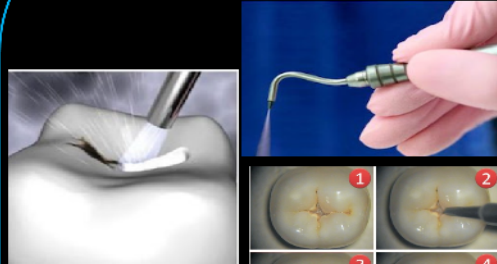

Air abrasion



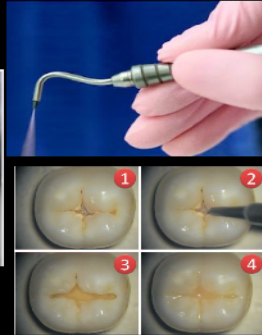

Fluorescence – aided caries excavation



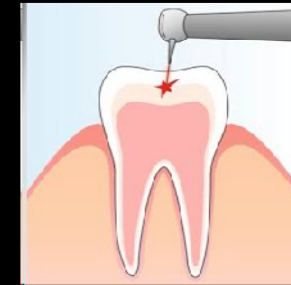

Laser excavation



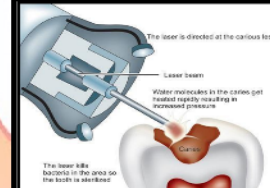

Conventional excavation with burs



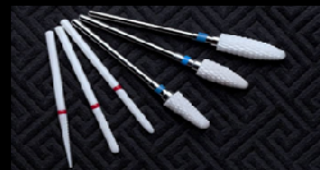

Ceramic burs



Tungsten carbide burs



Smartprep burs



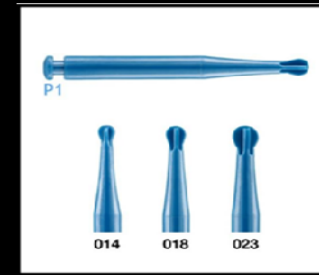

Polybur P