ARTIFICIAL INTELLIGENCE IN ENDODONTICS



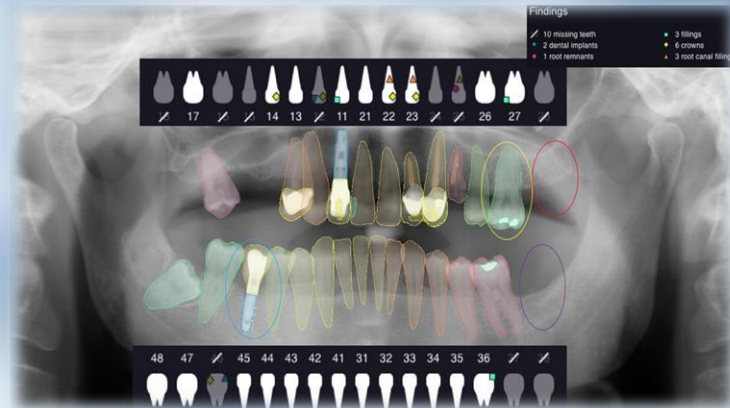

DIAGNOSIS



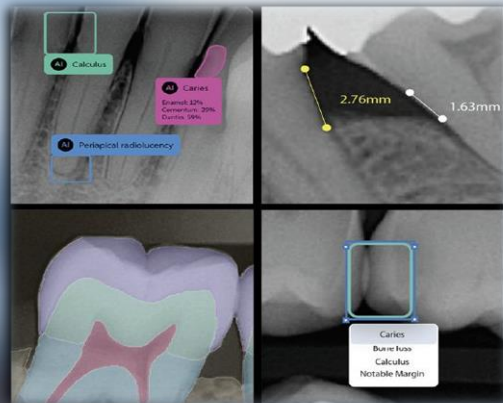

DETECTING DENTINAL CARIES



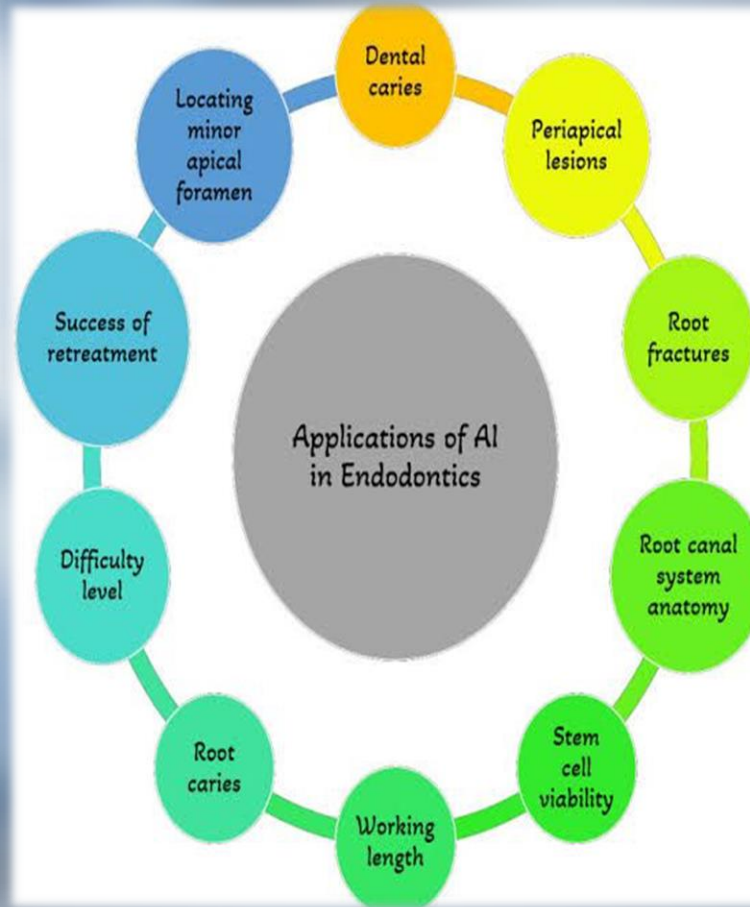

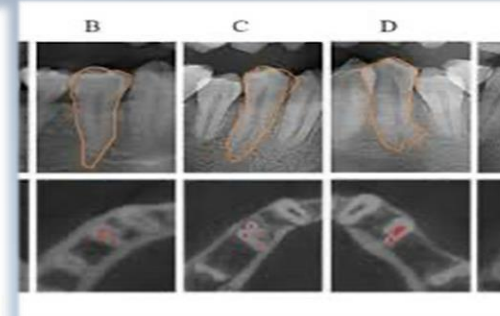

ROOT CANAL MORPHOLOGY



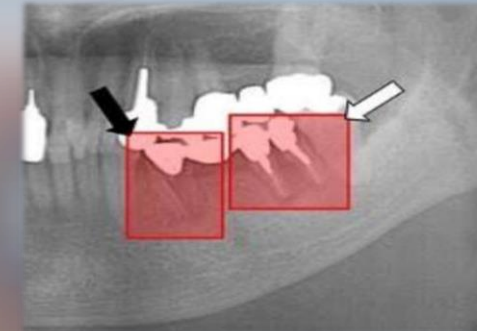

VERTICAL ROOT FRACTURES



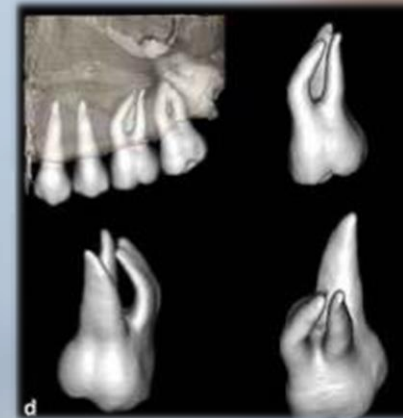

SEVERE DILACERATION OF MB ROOT



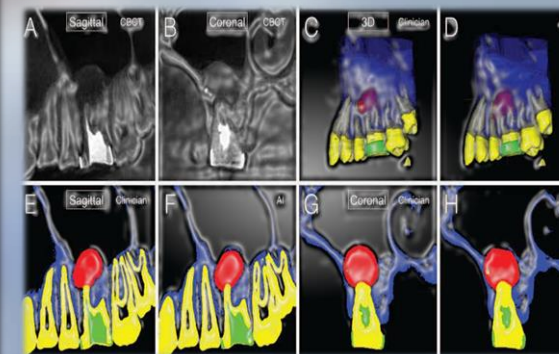

DETECTING PERIAPICAL LESIONS